# LESION DISTRIBUTION OF PRURITIC DOGS

### **Parasites**

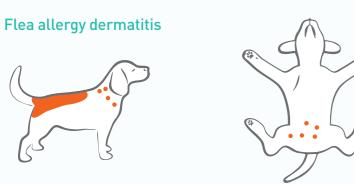

### Predominant lesions:

Acute: Erythematous macules, papules, crusted papules, acute moist dermatitis (hot spots) Chronic: Self-induced alopecia, lichenification, hyperpigmentation

### Sarcoptes scabiei infestation (sarcoptic mange, scabies)

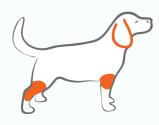

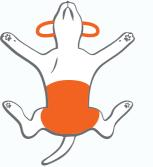

Predominant lesions: Papular eruption, erythema, scaling, excoriations

#### Demodecosis



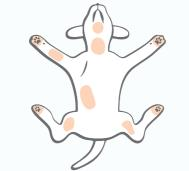

#### Predominant lesions:

Focal, multifocal or diffuse alopecia; erythema, comedones, follicular casts, scale, blue-grey hyperpigmentation in chronic cases. Papules, pustules, furunculosis and ulceration if secondary infection present.

#### Brought to you by Zoetis Dermatology portfolio:



## CY TOPOINT.

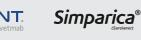

### **Secondary infection**

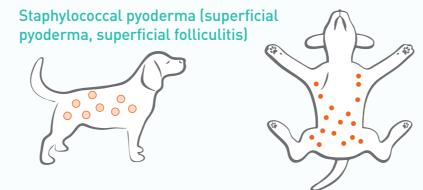

#### Predominant lesions:

Acute: Papules, pustules, epidermal collarettes, circular patches of alopecia

Chronic: lichenification, hyperpigmentation, greasiness, scaling

#### Malassezia dermatitis

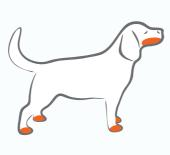

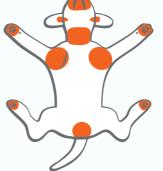

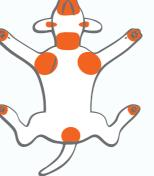



### Predominant lesions: erosions

### Predominant lesions:

Erythema, yellowish/brownish greasy scale, hyperpigmentation in chronic cases

### The itch score

0	2	4	6	8	10
Normal dog	Very mild itching	Mild itching	Moderate itching	Severe itching	Extremely severe itching
Itching is not a problem.	Occasional episodes of itching.	Moderately frequent episodes of itching, occasionally at night.	Regular episodes of itching when the dog is awake. Itching may occur at night and wake the dog.	Prolonged episodes of itching when the dog is awake. Itching occurs at night and also when eating, playing or exercising or being distracted	Dog is scratching, chewing, licking almost continuously. Itching practically never stops, regardless of what else is happening around the dog.



Clavulox



### Allergic conditions





Predominant lesions:

Erythema, excoriations, lichenification, hyperpigmentation. Often complicated by secondary staphylococcal and Malassezia infections.

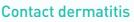



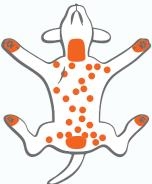

Erythematous macules, papules, lichenification, hyperpigmentation,